# Hemostatic differences between the portal and systemic circulation

Ton Lisman, Department of Surgery, UMC Groningen, The Netherlands



## Changing insights in the pathogenesis of portal vein thrombosis

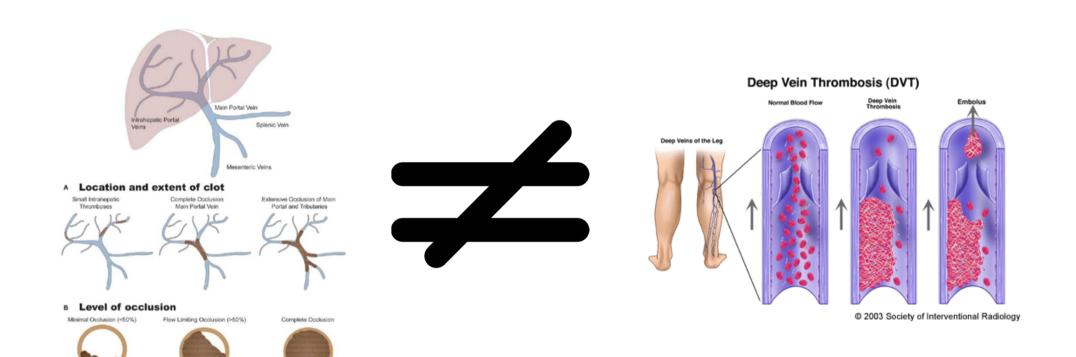

## Unique characteristics of the portal vein

The portal vein drains blood to the liver

The portal vein lacks venous valves

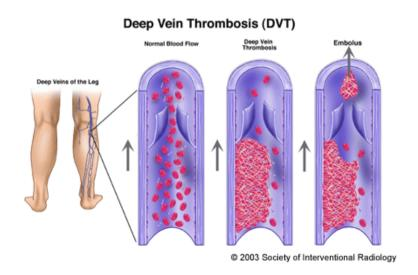

## Hypercoagulability and DVT

Hypercoagulability is a well-established risk factor for development of DVT

Acquired & hereditary hypercoagulable states

Blood type

FVleiden, prothrombin G20210A, AT deficiency.....

High levels of coagulation factors

Hypofibrinolysis

. . . . . .

## Hypercoagulability and PVT

- The role of hypercoagulability in the development of PVT is unclear and challenged in a recent prospective study (*J Hepatol. 2021 Dec;75(6):1367-1376*)
- Contradictory data on FVleiden and prothrombin G20210A
- Blood type is not a risk factor for PVT development (*Liver Int. 2020;40(6):1415-1426*)

## Is PVT really a thrombotic phenomenon?

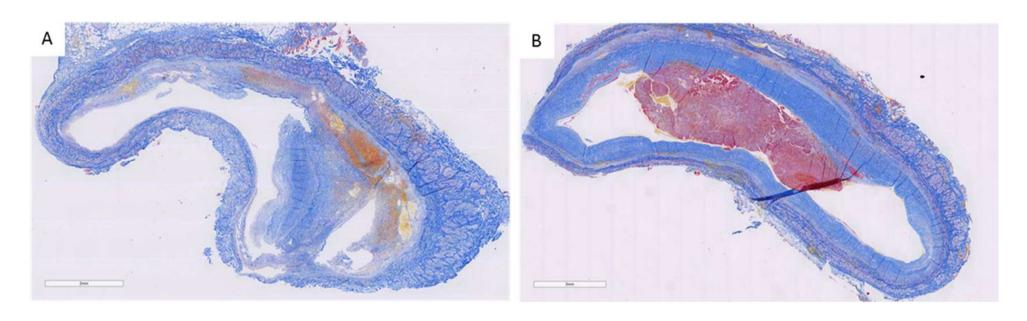

MSB-stained sections. Collagen – blue; RBC's – yellow; fibrin – orange/red

Hepatology 2022; 75(4):898-911

# Changes in the portal and splenic veins in portal hypertension and their relation to splenomegaly

JOHN B. WILSON

From the Department of Pathology, University of Edinburgh

synopsis This paper is a pathological study on the portal veins demonstrating that the changes in the portal circulation and in the spleen reflect the degree or duration of portal hypertension.

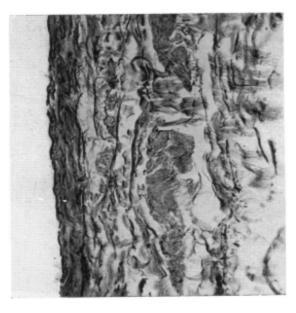

A normal portal vein. (Weigert and van Gieson. FIG. 1. × 220.)

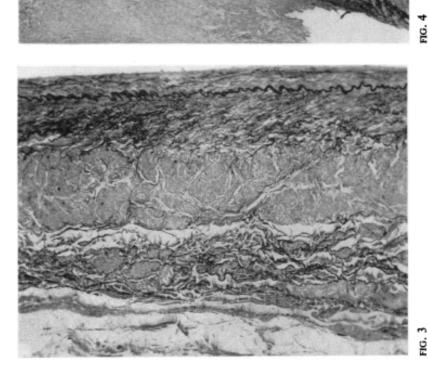

FIG. 4

FIG. 3. Portal vein, group III, with more marked hypertrophy of the muscular coats and definite, usually diffuse, intimal thickening. (Weigert and van Gieson. × 80.)
FIG. 4. Portal vein, group IV, showing well-marked intimal thrombosis superimposed on the changes noted in group III. (Weigert and van Gieson. × 15.)

## Does a hypercoagulable environment in the portal vein contribute to PVT development?

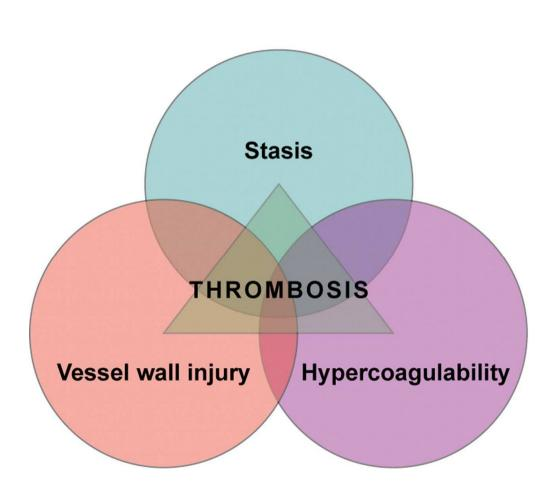

# Does a hypercoagulable environment in the portal vein contribute to PVT development?

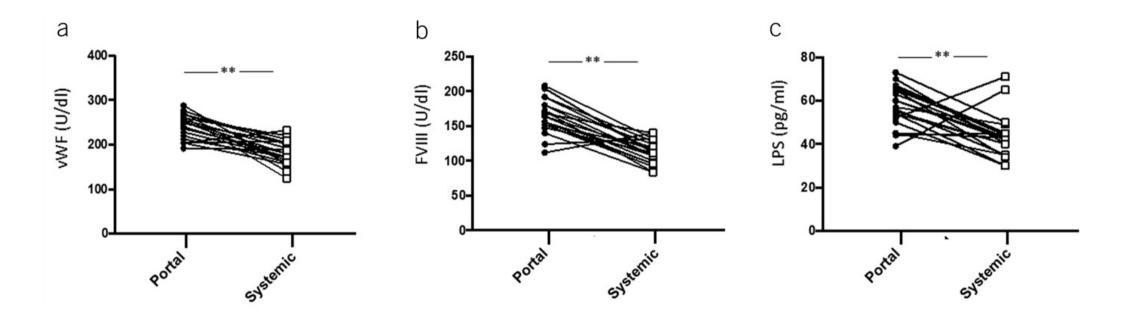

# Comparative study of coagulation and thrombin generation in the portal and jugular plasma of patients with cirrhosis

Bénédicte Delahousse<sup>1+</sup>; Valérie Labat-Debelleix<sup>2</sup>\*; Loic Decalonne<sup>1</sup>; Louis d'Alteroche<sup>2</sup>; Jean-Marc Perarnau<sup>2</sup>; Yves Gruel<sup>1,3</sup>
Department of Haematology-Haemostasis, University Hospital of Toux, France; <sup>2</sup>Department of Gastroenterology and Hepatology, University Hospital of Tours, France;
<sup>1</sup>U618 Inserm "Proteases et vectorisation pulmonaires", University François Rabelais, Tours, France

# Endothelial Damage of the Portal Vein is Associated with Heparin-Like Effect in Advanced Stages of Cirrhosis

Sarah Shalaby<sup>1,\*</sup> Paolo Simioni<sup>2,\*</sup> Elena Campello<sup>2</sup> Luca Spiezia<sup>2</sup> Sabrina Gavasso<sup>2</sup>
Debora Bizzaro<sup>1</sup> Romilda Cardin<sup>1</sup> Francesco D'Amico<sup>3</sup> Enrico Gringeri<sup>3</sup> Umberto Cillo<sup>3</sup>
Giulio Barbiero<sup>4</sup> Michele Battistel<sup>4</sup> Alberto Zanetto<sup>1</sup> Alessandro Ruzzarin<sup>1</sup> Patrizia Burra<sup>1</sup>
Marco Senzolo<sup>1</sup>

# Ongoing Prothrombotic State in the Portal Circulation of Cirrhotic Patients

Francesco Violi¹, Domenico Ferro¹, Stefania Basili¹, Raffaella Lionetti², Elisabetta Rossi¹, Manuela Merli², Oliviero Riggio², Mario Bezzi³, Livio Capocaccia²

From the 1stituto I Clinica Medica, 211 Cattedra di Gastroenterologia, 3 stituto di Radiologia, Università "La Sapienza", Rome, Italy

## Since the liver clears markers of hypercoagulability, sampling sites may be relevant

- 51 patients with cirrhosis undergoing TIPS at Hospital Clinic Barcelona
  - Portal vein
  - Hepatic vein
  - Jugular vein

## VWF in the portal circulation

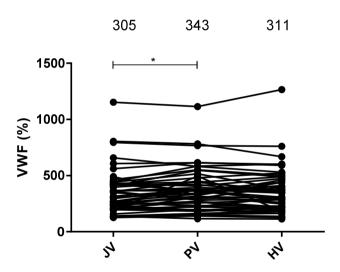

## VWF in the portal circulation

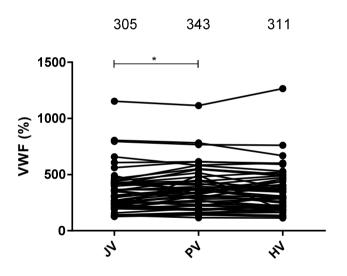

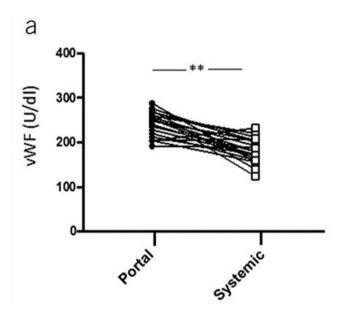

## Confirmation in independent 47 patient cohort

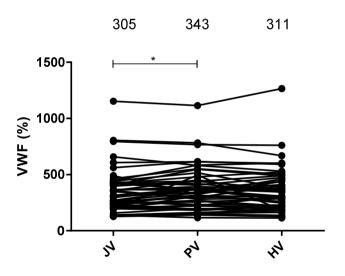

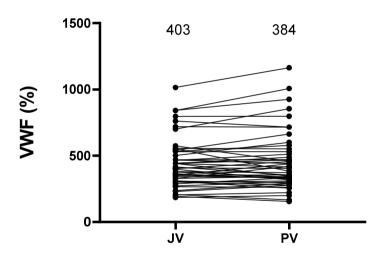

## Thrombin generation and fibrin breakdown in the portal circulation

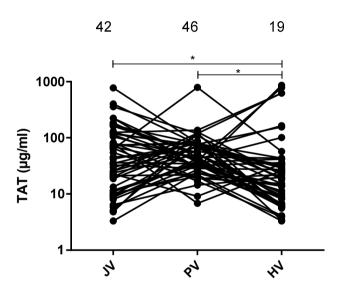

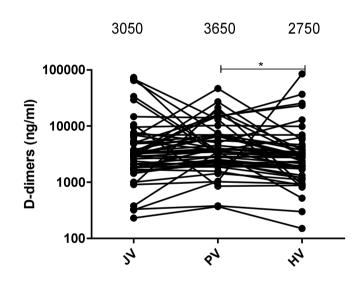

## Confirmation in independent cohort

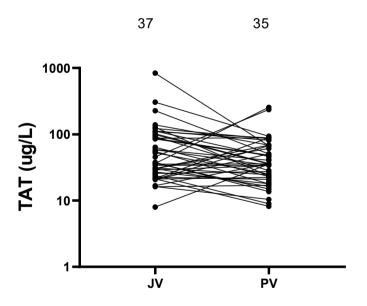

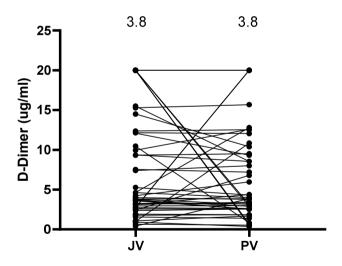

## Inflammation in the portal circulation

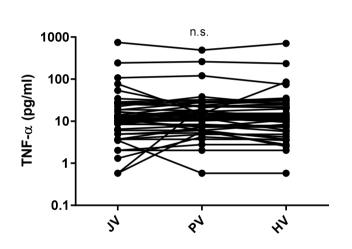

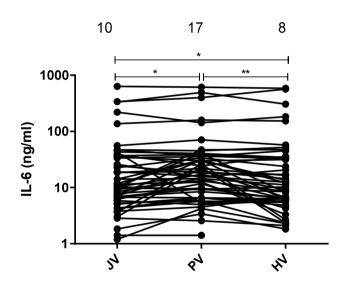

### Conclusions

- In contrast to previously published data, we find no clear hypercoagulable phenotype in the portal vein
- Confirmed in an independent cohort (unpublished)
- The differences between our results and those of others may relate to
  - Patient characteristics (including etiology of disease and clinical status)
  - Blood sampling techniques
  - The timing of sampling during the TIPS procedure

## Acknowledgements





Ellen Driever, Fien von Meijenfeldt, Jelle Adelmeijer, Robert Porte



**Dutch Thrombosis Foundation** 



Juan Carlos Garcia-Pagan, Marta Magaz, Fanny Turon, Virginia Hernandez-Gea, Anabel Blasi, Constantino Fondevila



Vishal Patel, William Bernal, Yoh Zen